Third

molars.

Impacted wisdom teeth.







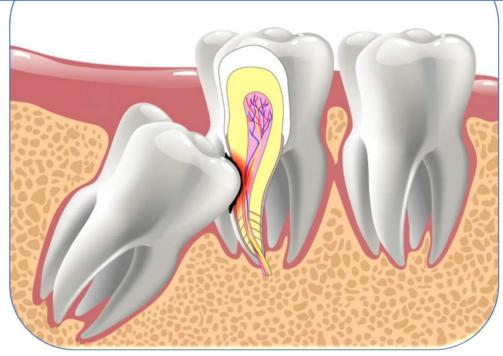

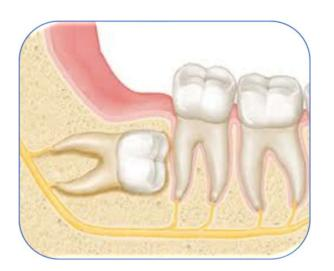

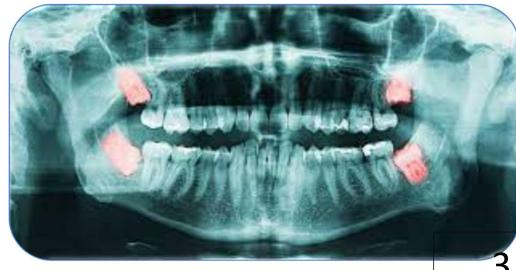

Dr. Colin Richman; Periodontics; www.IntegratedDentalSeminars.Net